

## Amalgam Tattoo

## Pearls

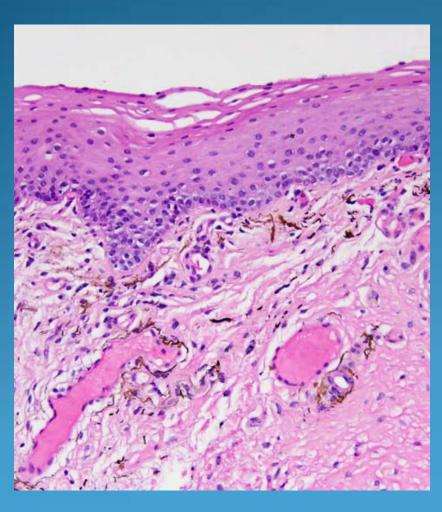

 Slender pigmented strands within histiocytes, usually perivascular

Rule out blue nevus